

J GIRON – P FAJADET

H, 46 ans

Maladie connue suivie en Rhumato



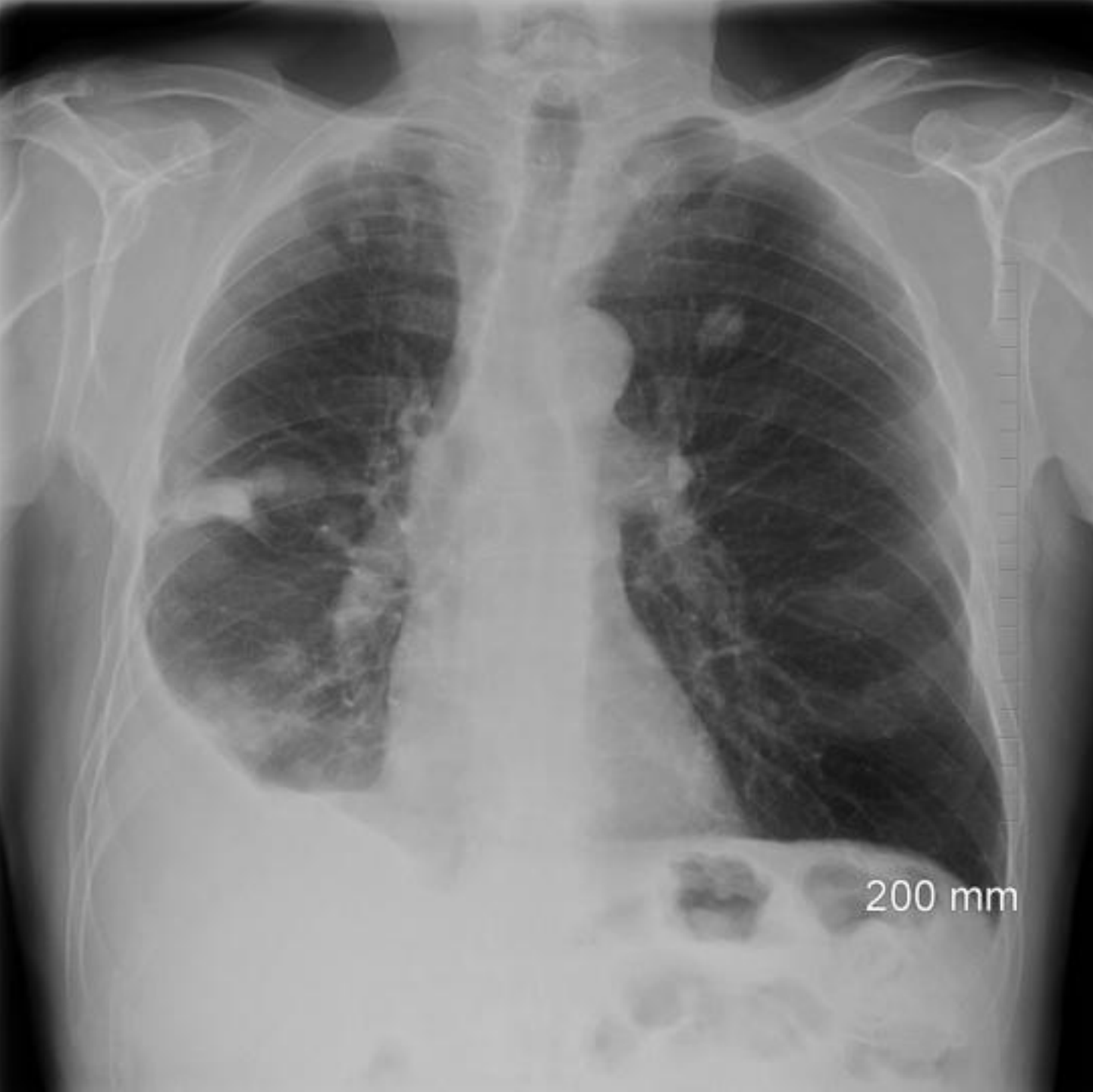

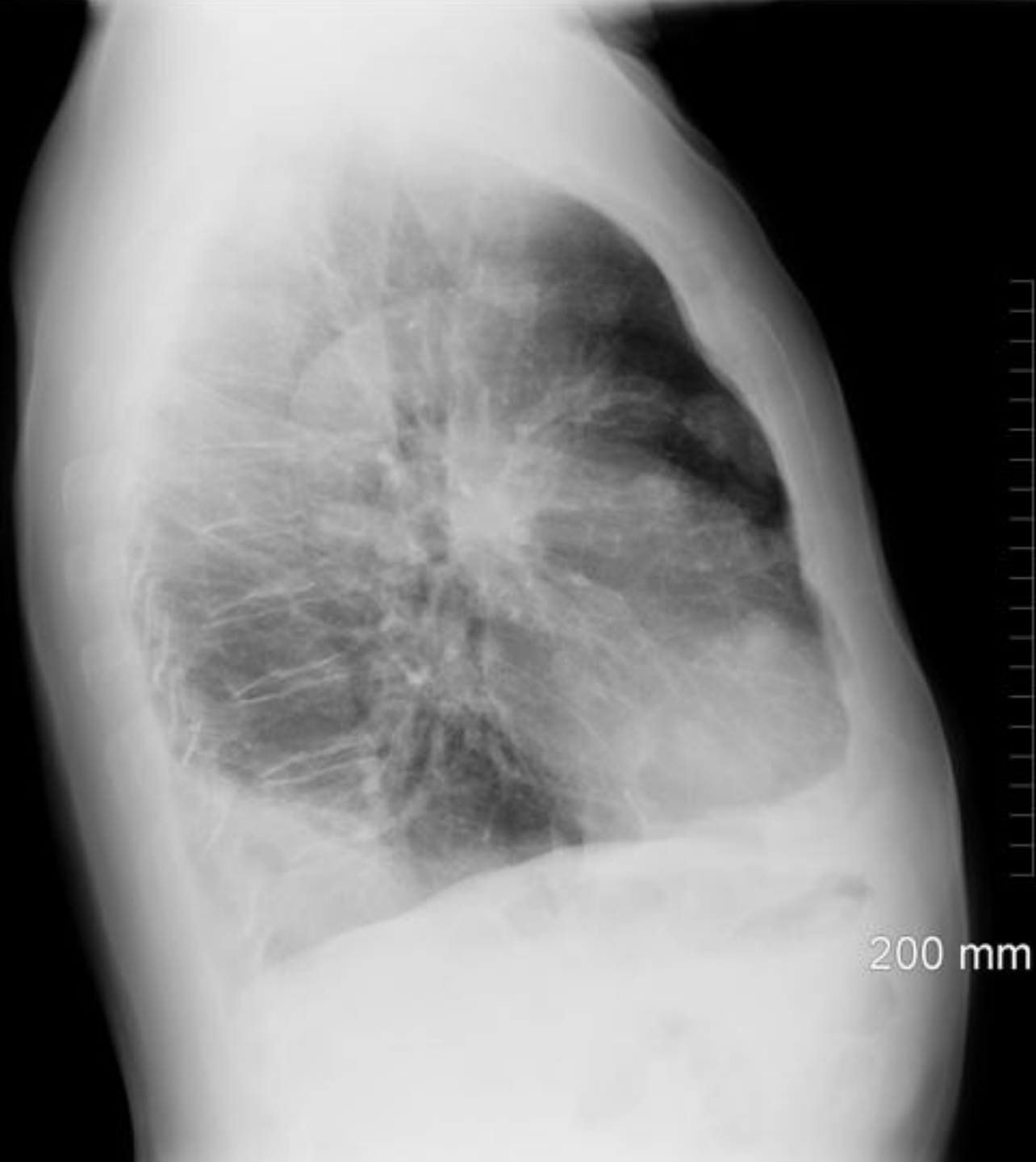

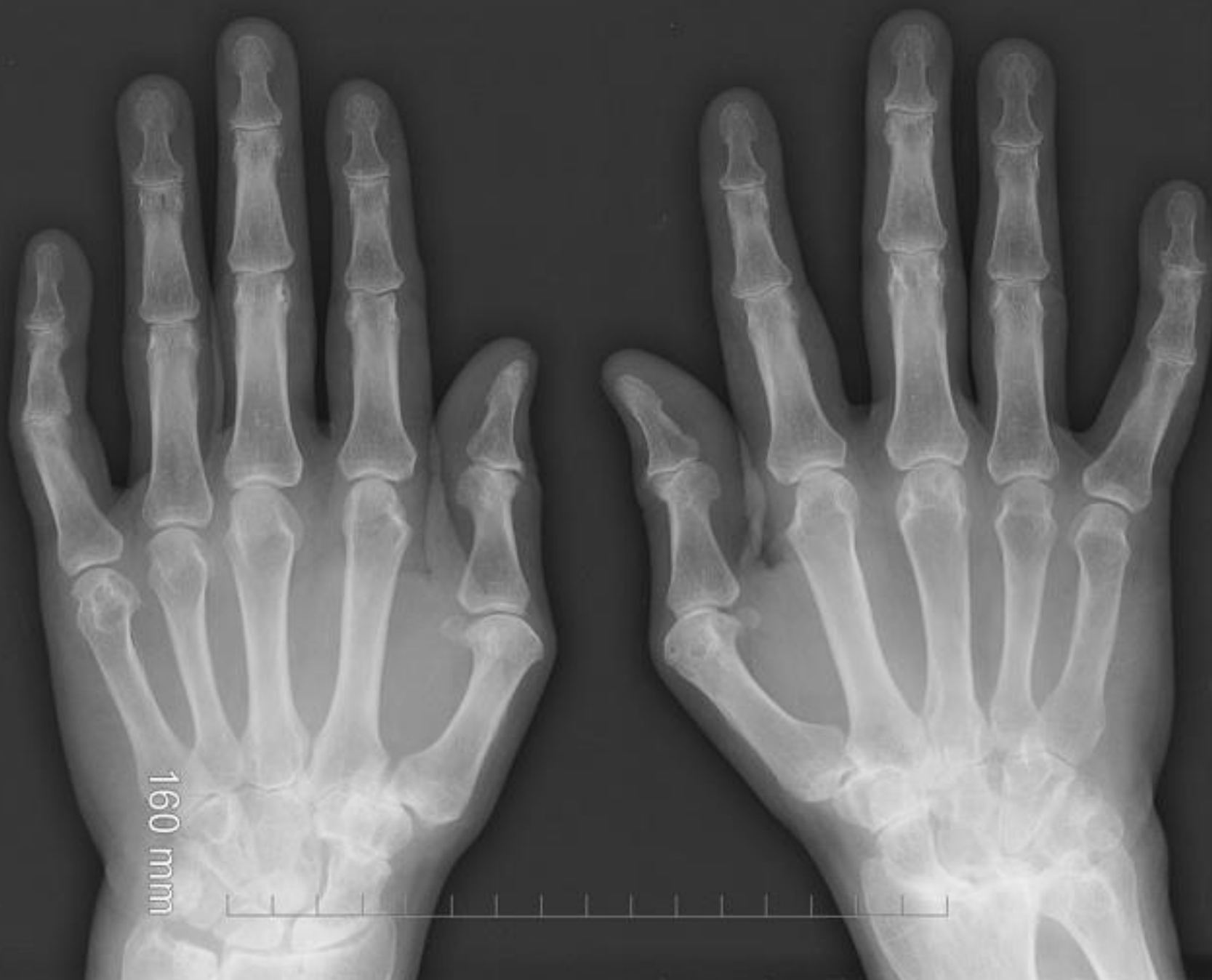

160 mm











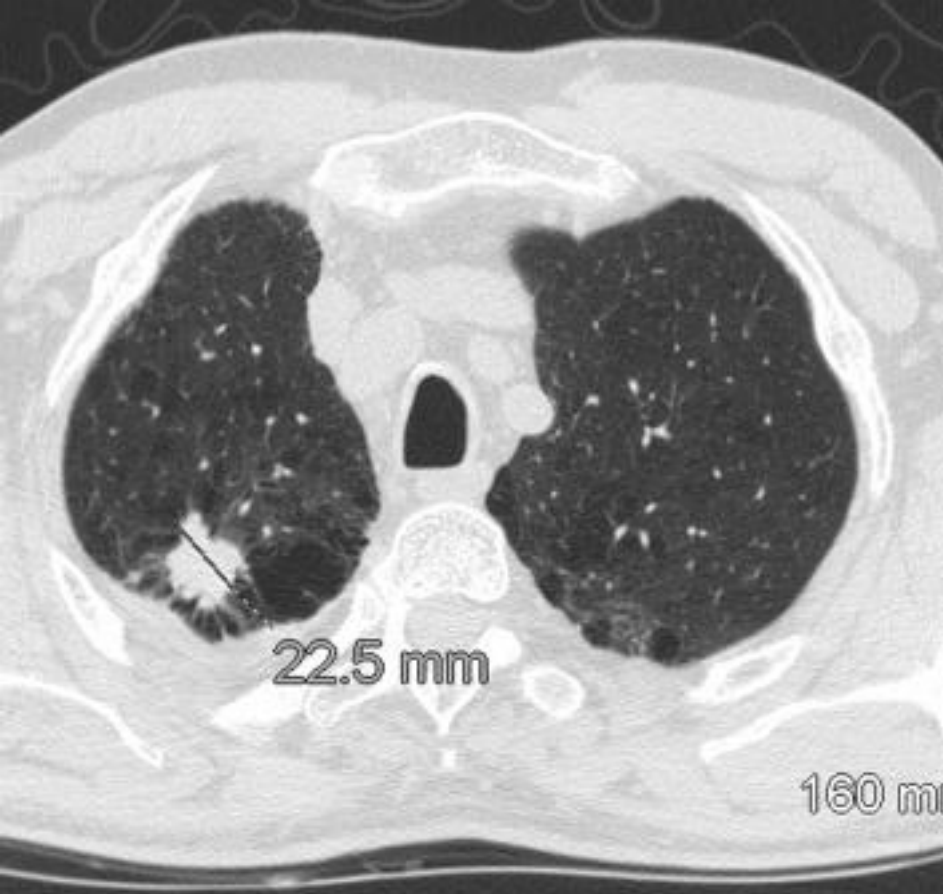

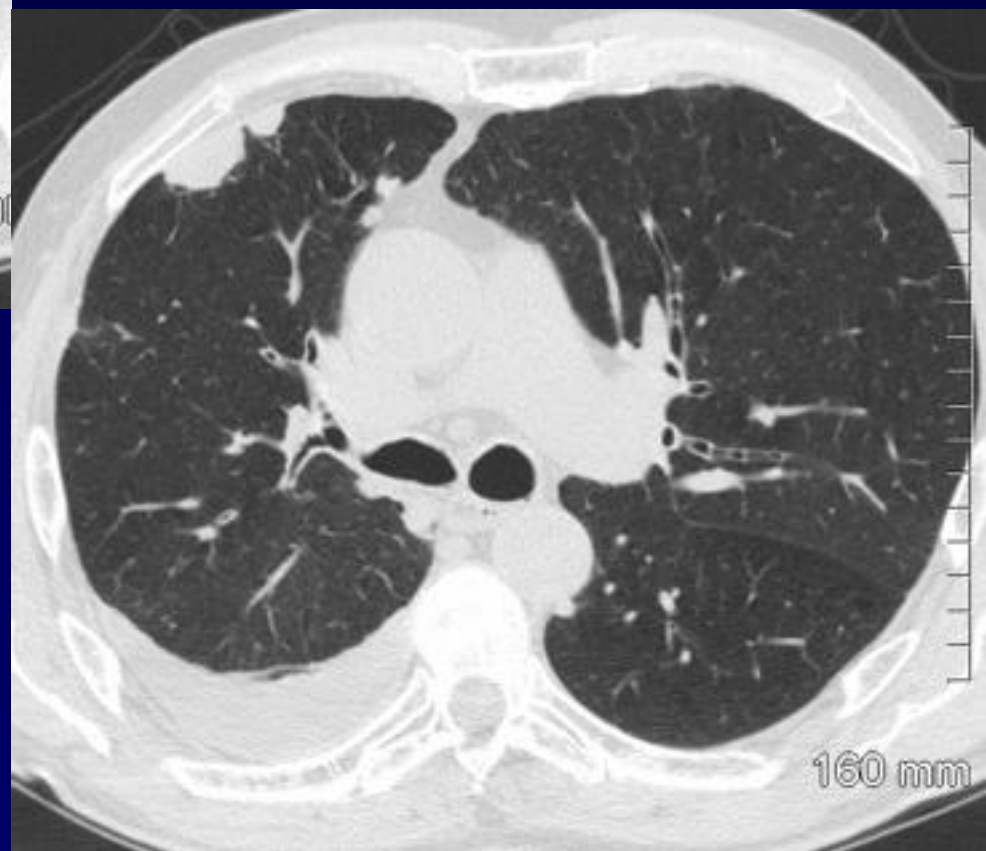

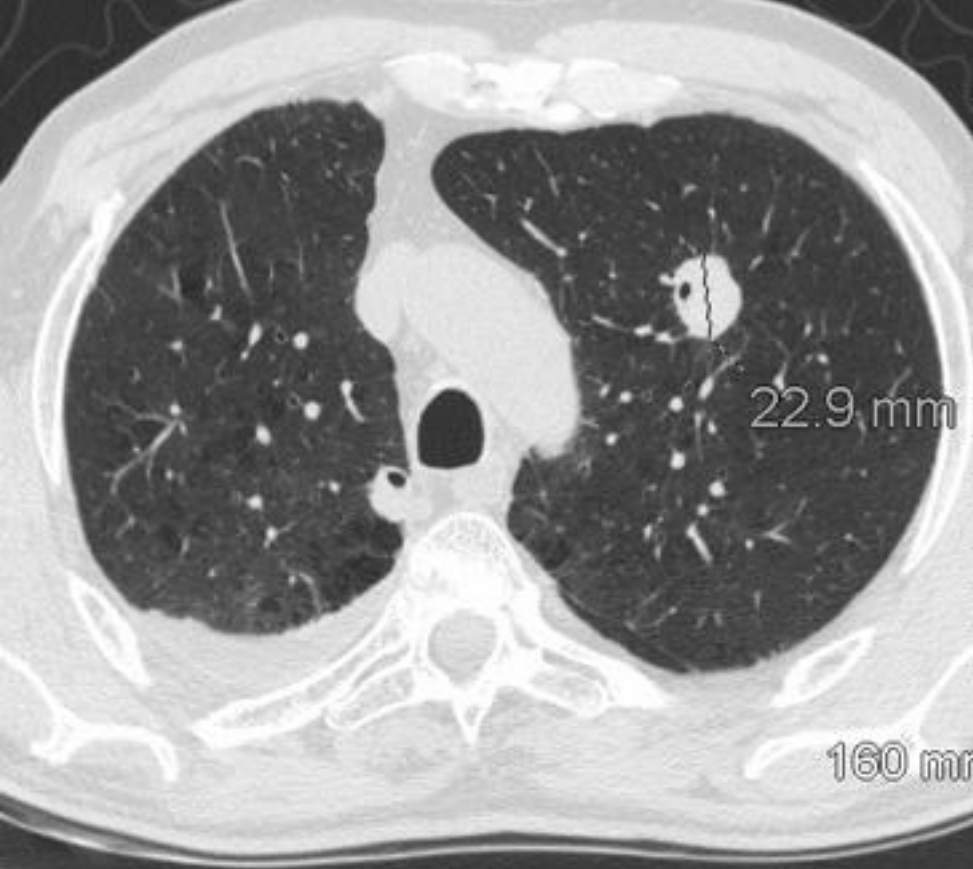

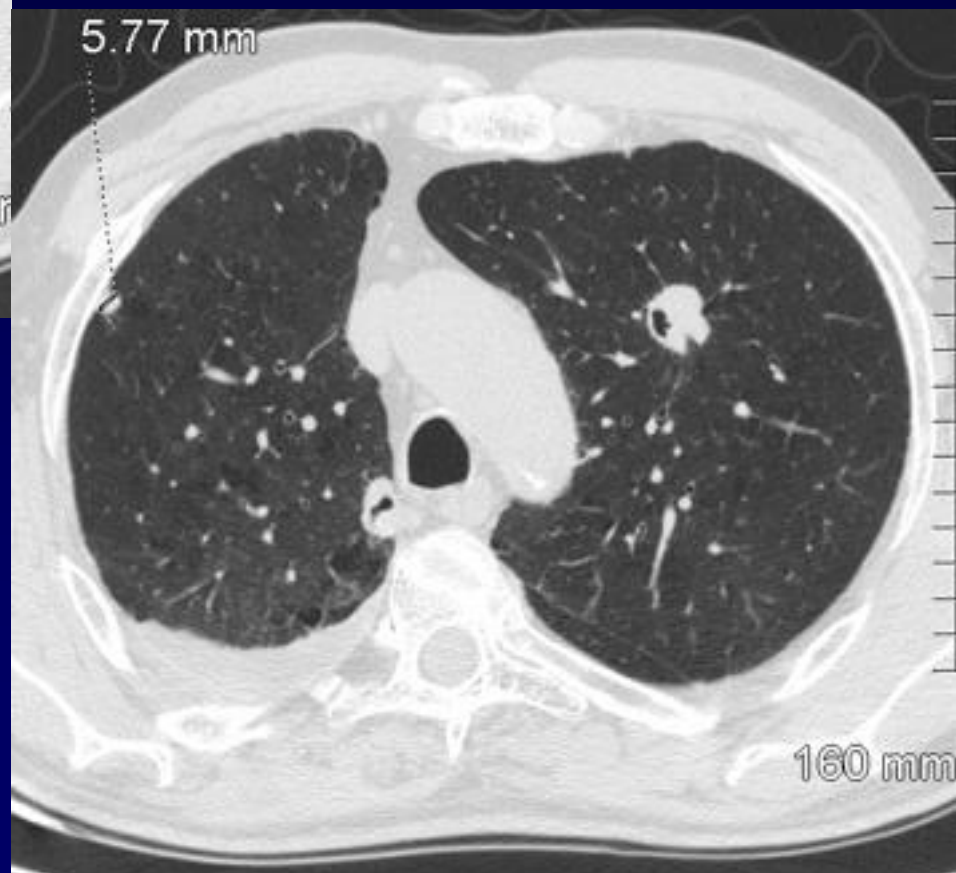

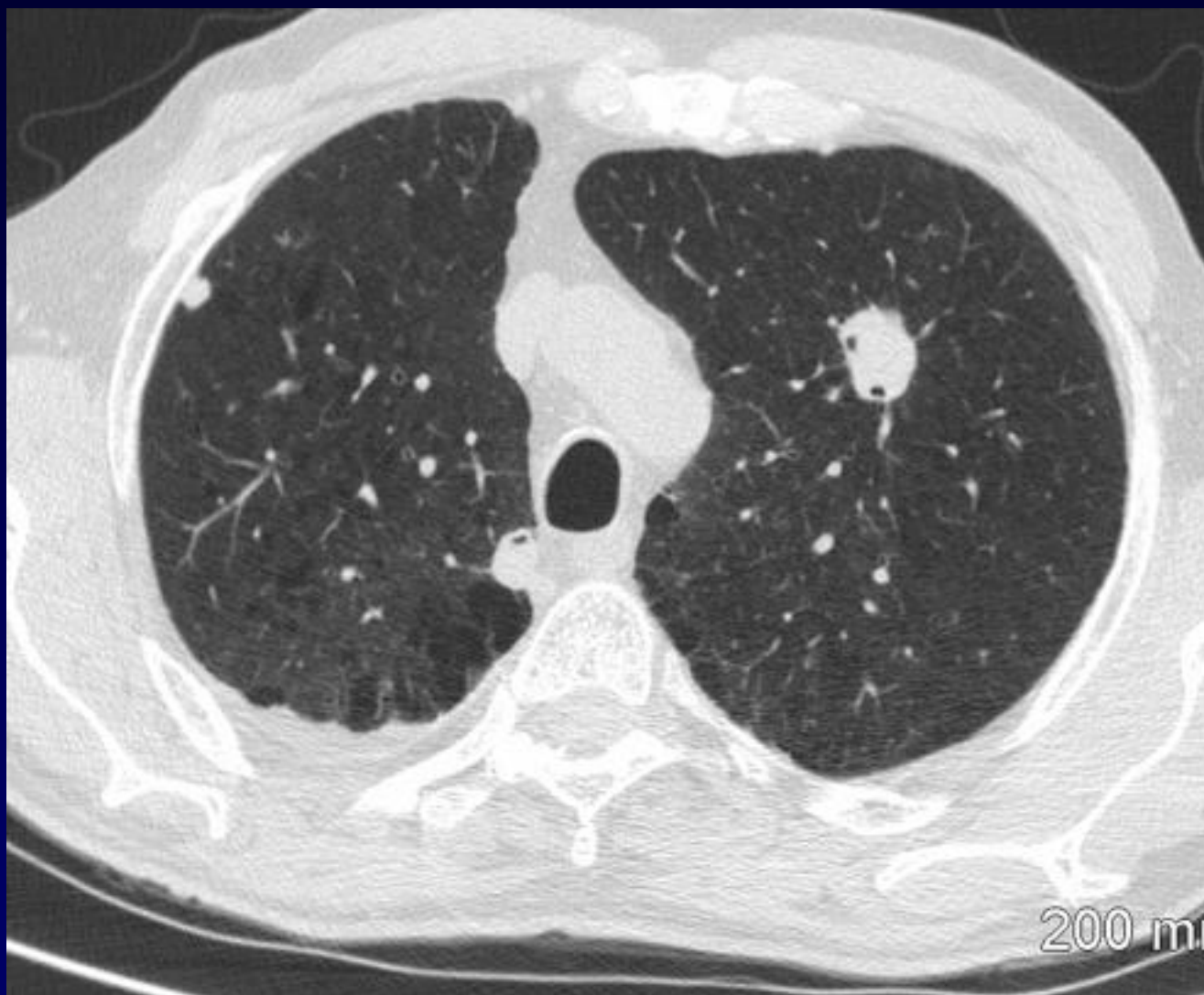

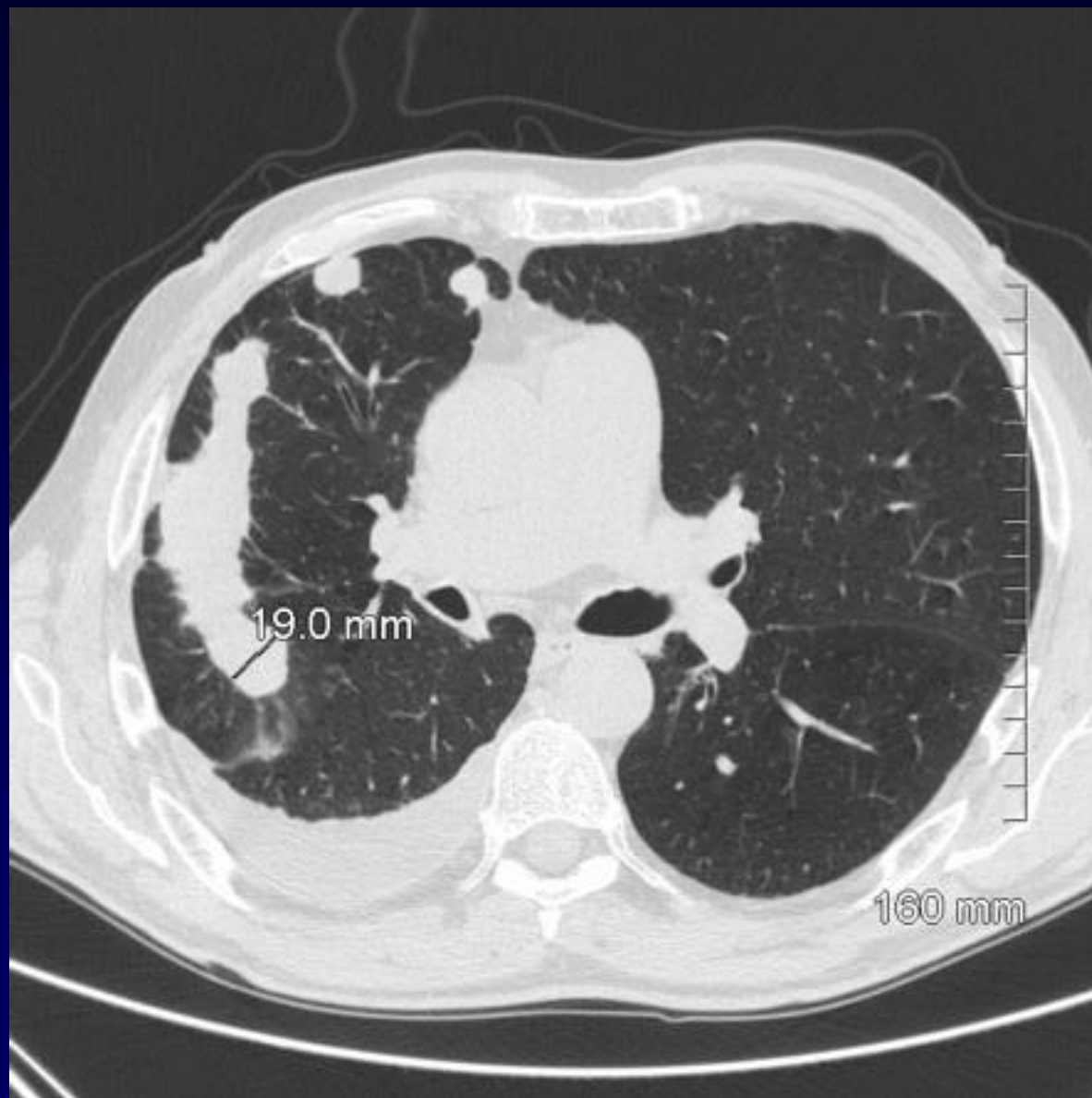

Diagnostic

PR

Epanchement pleural

Multiplés nodules « nécrobiotiques »
noter une disposition « alignée » sous pleurale